

CERAMENT[®]

BONE VOID FILLER

CASE REPORT

Medical Education Series

Complex Pelvic Triflange Revision

Andrew J. Wassef, MD
Lakewood, CA



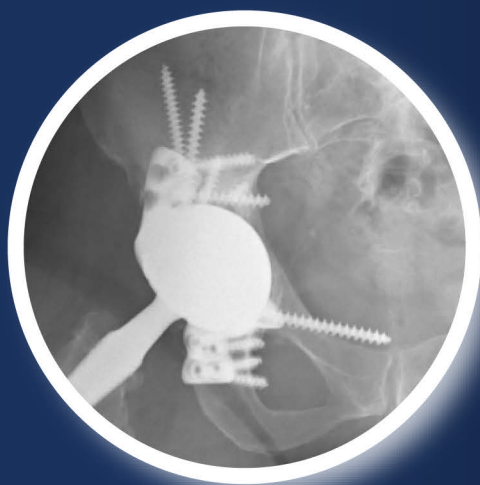

PATIENT AND DIAGNOSIS

61 year old patient with painful right total hip arthroplasty (THA).

- Primary metal-on-metal (MOM) THA approximately 12 years prior.
- Revision performed by Orthopedic Surgery Specialist (OSS).
- Severe osteolysis with pelvic discontinuity, revision cup with femoral head allograft used.
- Pre-op radiographs show failed revision with progressive protrusion of acetabular component.

TREATMENT

Complex pelvic triflange revision with structural support and use of CERAMENT® BONE VOID FILLER for reconstitution of medial bone stock.

OUTCOME

At 1 year follow up shows good bone formation and patient is pain free and doing well.



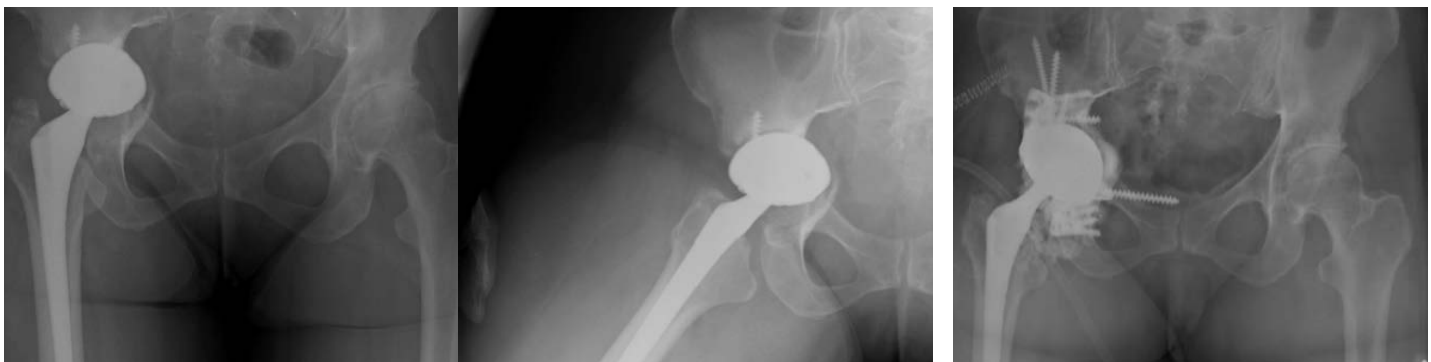

Pre-op: Radiographs show failed revision with progressive protrusion of acetabular component.

Post-op.

FOLLOW UP RADIOGRAPHS



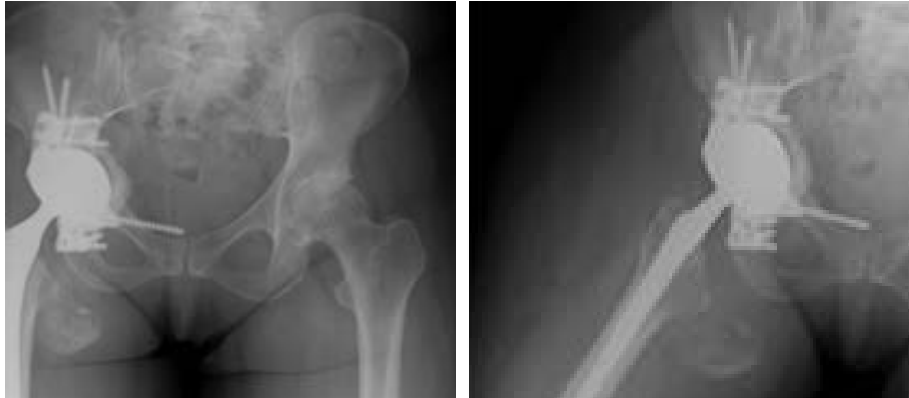

6 Week follow up.



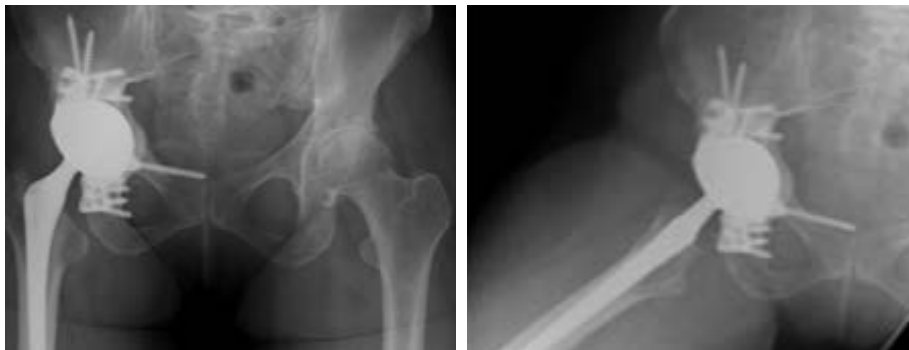

6 Month follow up.



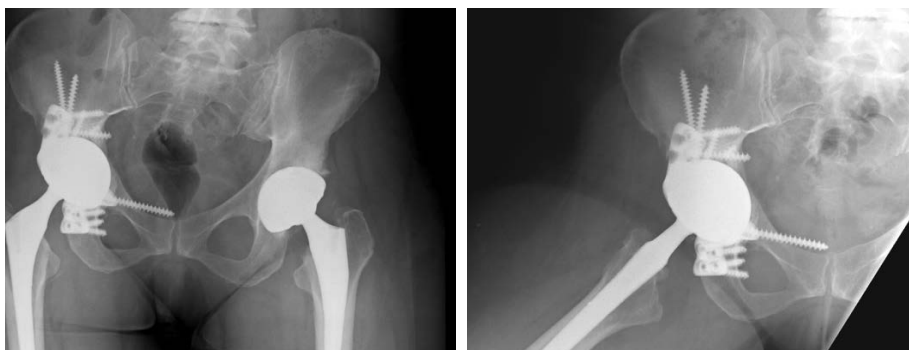

1 Year follow up.



BONESUPPORT AB
Ideon Science Park,
Scheelevägen 19
SE-223 70 Lund,
Sweden

T: +46 46 286 53 70
F: +46 46 286 53 71
E: info@bonesupport.com

BONESUPPORT, INC
60 William St, Suite 330
Wellesley, MA 02481

T: 1.877.719.6718
E: us.sales@bonesupport.com
W: bonesupport.com